

OBJECTIVE STRUCTURED CLINICAL EXAMINATION

OBJECTIVE STRUCTURED PRACTICAL EXAMINATION





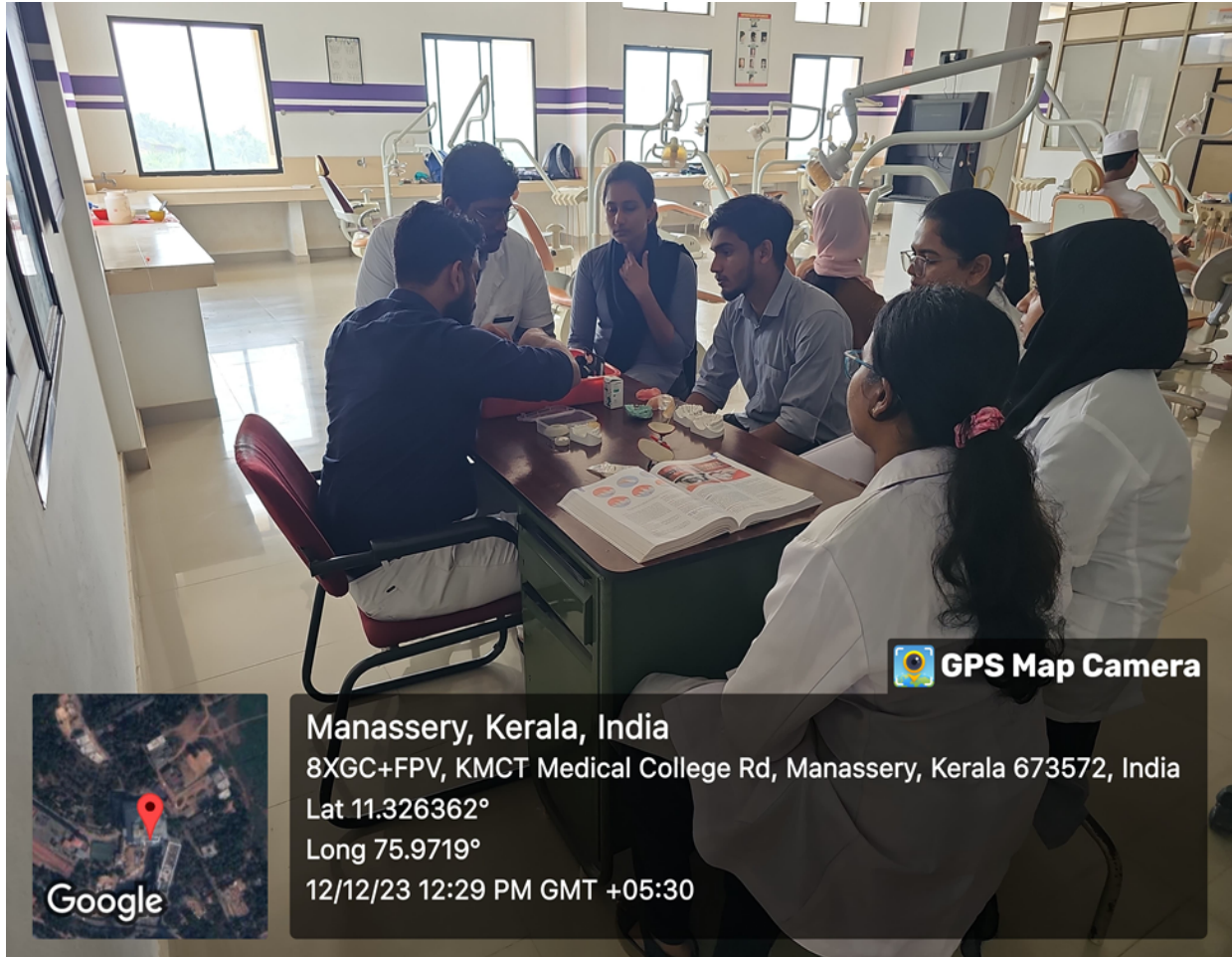

YAW :
Rotation of the jaw or dentition to one side or the other around a vertical axis. Producing skeletal or dental midline discrepancy.
Eg: Canine rotation, Molar relation, Anterior cross bite, Overjet.

Submitted by: Anjana P. Irshina A. Saranya Babu,
Lakshmi Babu, Vishnu Raj, Ajmal I - Final Year Part I 2019-20

Stages in vertical development are:
Stage 1: Initiation
• Inferior border of C2, C3 and C4
• Flat at this stage. Ventrals wedge shaped, superior borders tapered from posterior to anterior.
Stage 2: Transition
• Concavities in the inferior borders of C2 and C3. Concavity beginning to develop in the inferior border of C4. Bodies of C3 and C4 rectangular in shape.
Stage 3: Maturation
• More accentuated concavities seen in the inferior borders of C2, C3 and C4. Bodies of C3 and C4 nearly square in shape.
Stage 4: Completion
• Deep concavities seen in the inferior borders of C2, C3 and C4. Bodies of C3 and C4 square or greater in vertical than CA horizontal direction.

  **GPS Map Camera**

Manassery, Kerala, India
8XGC+JQ9, Manassery, Kerala 673572, India
Lat 11.326364°
Long 75.971906°
12/12/23 12:28 PM GMT +05:30

Google



   **GPS Map Camera**

Manassery, Kerala, India

8XGC+FPV, KMCT Medical College Rd, Manassery, Kerala 673572, India

Lat 11.326351°

Long 75.971901°

12/12/23 12:27 PM GMT +05:30

